

FIG. 1A

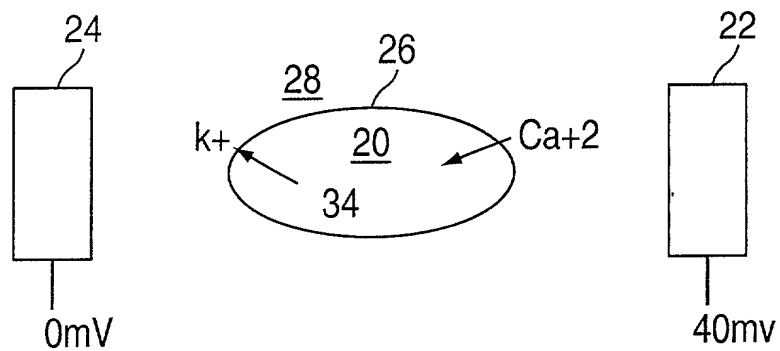

FIG. 1B

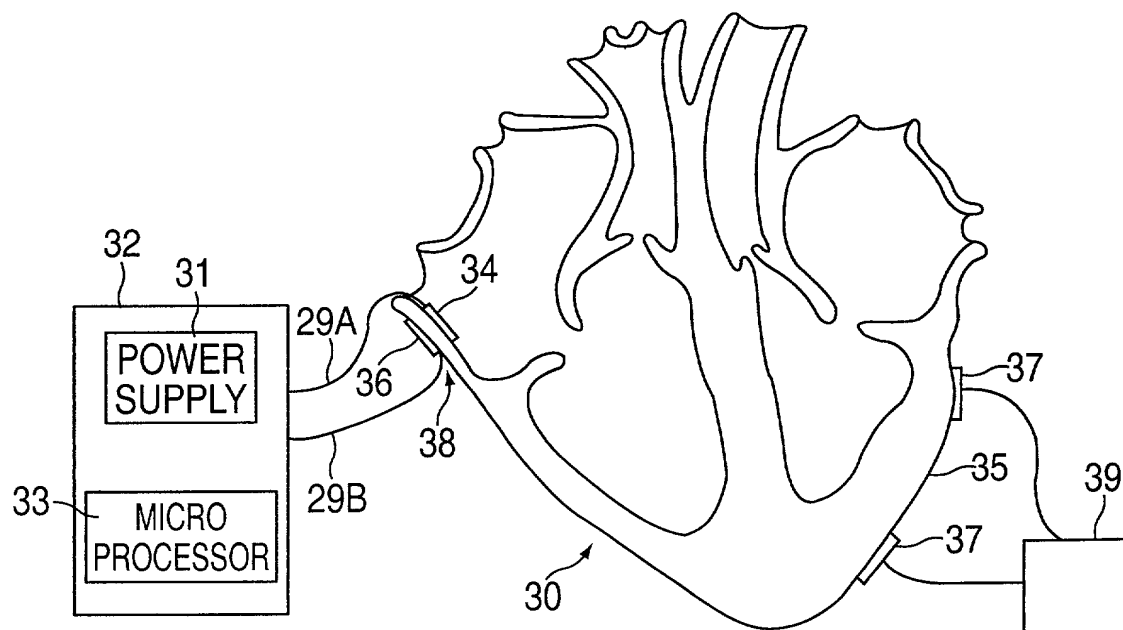

FIG. 2

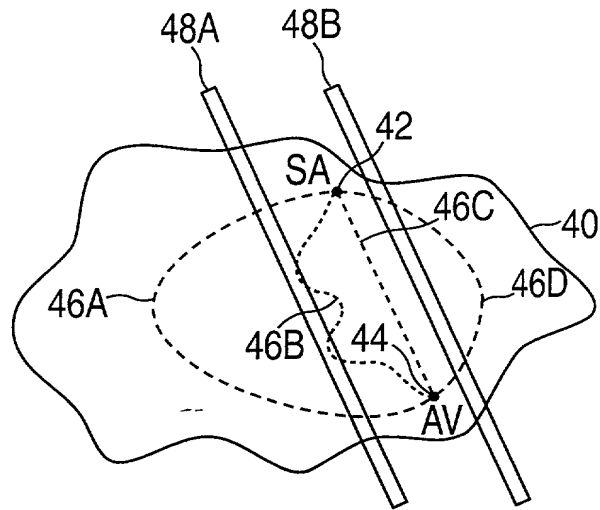

FIG. 3

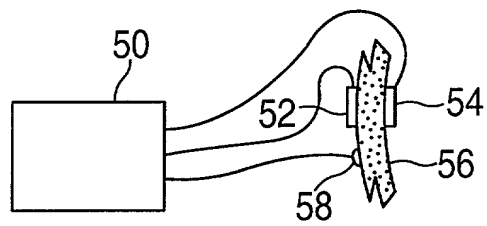

FIG. 4A

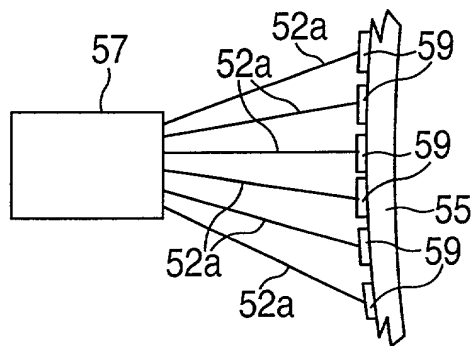

FIG. 4B

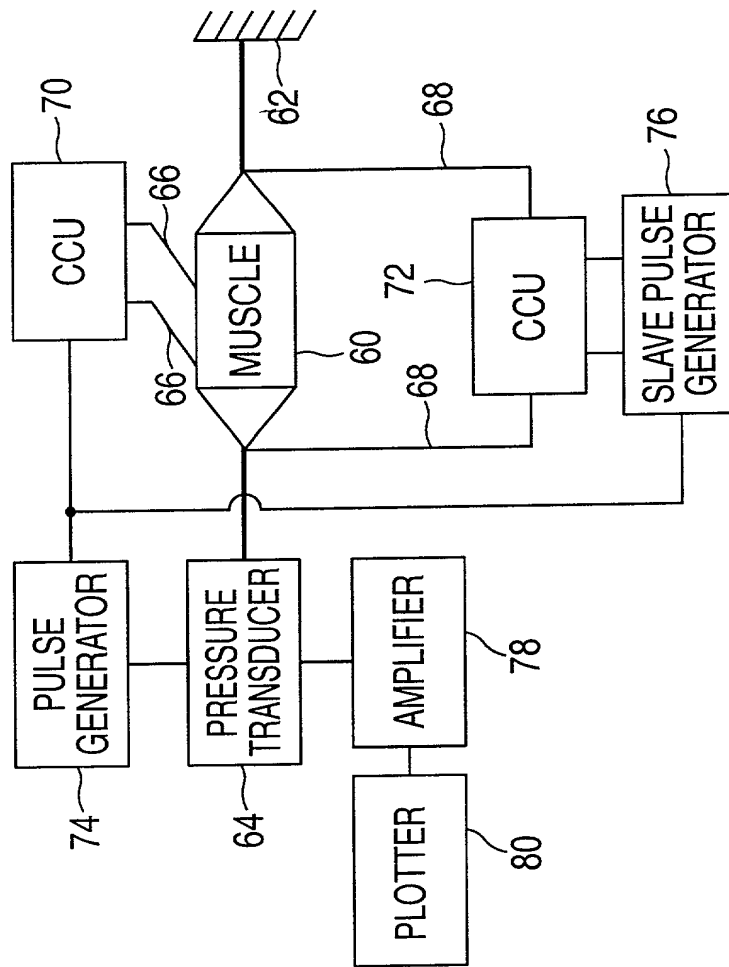

FIG. 5

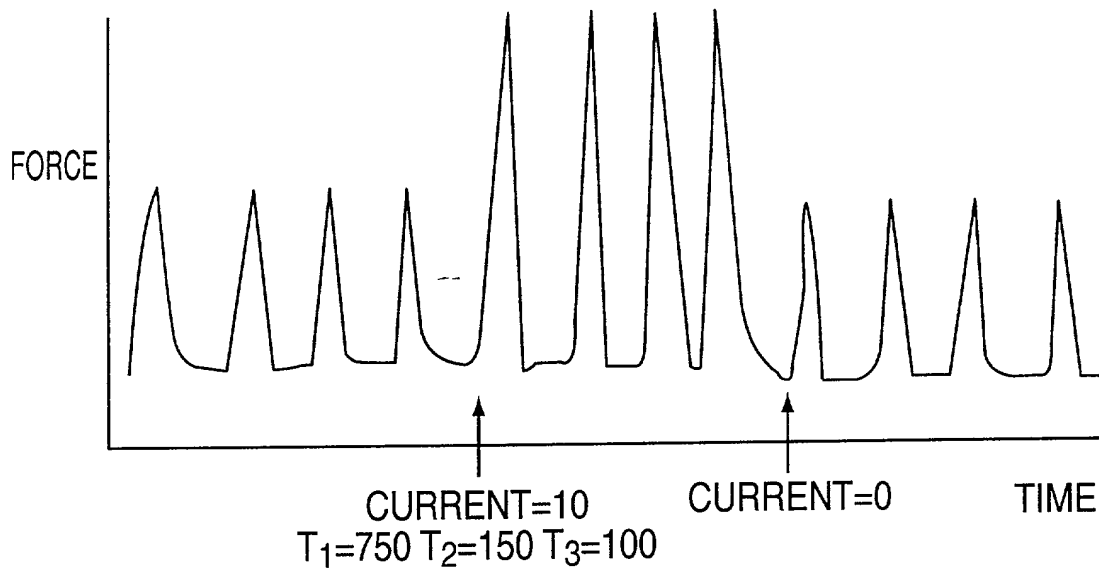

FIG. 6A

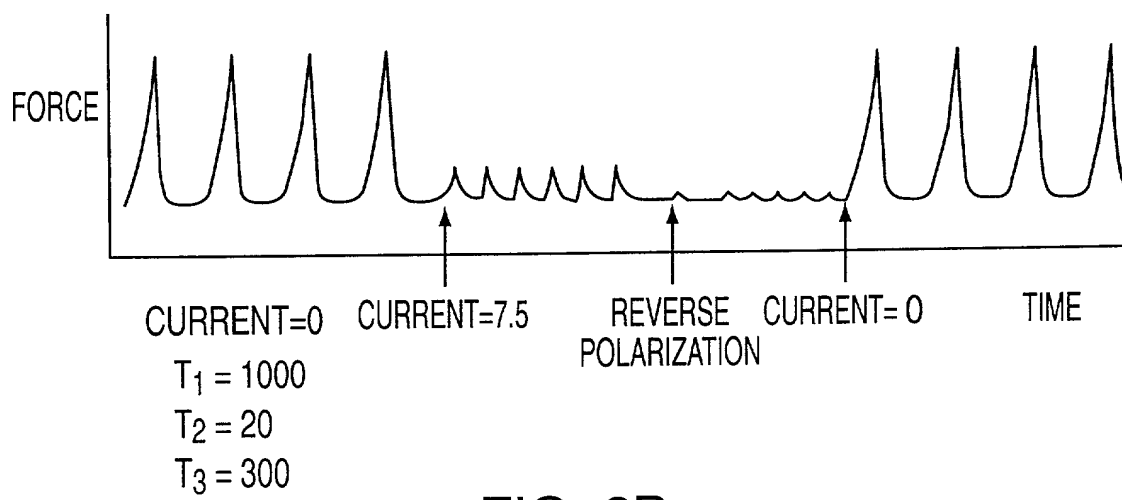

FIG. 6B

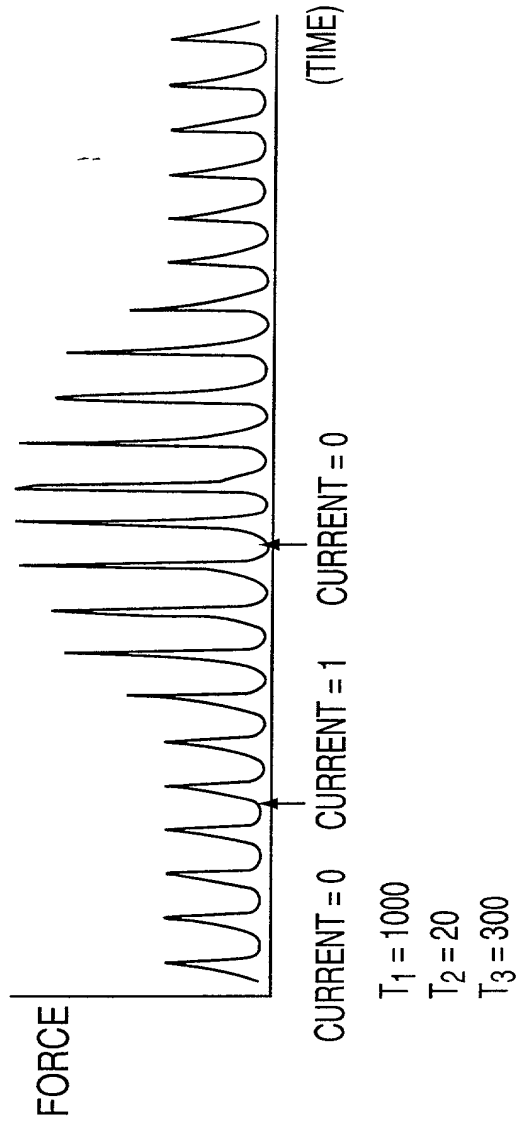

FIG. 6C

7/25

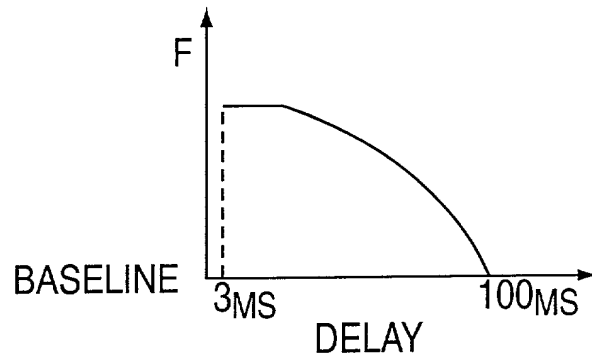

FIG. 7A

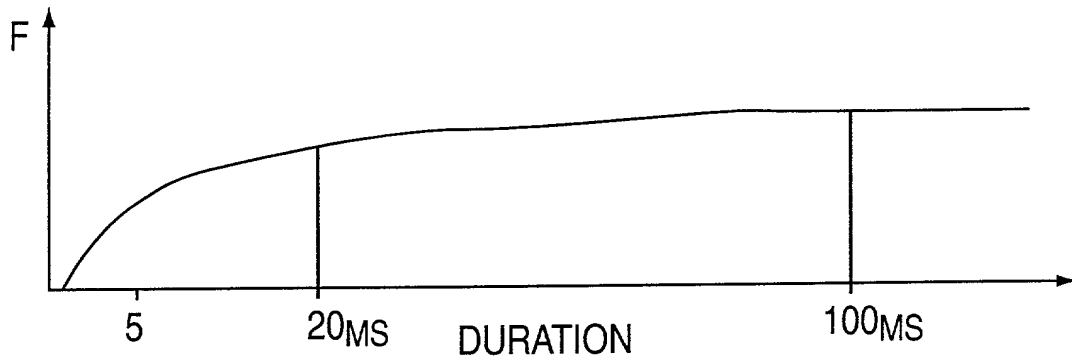

FIG. 7B

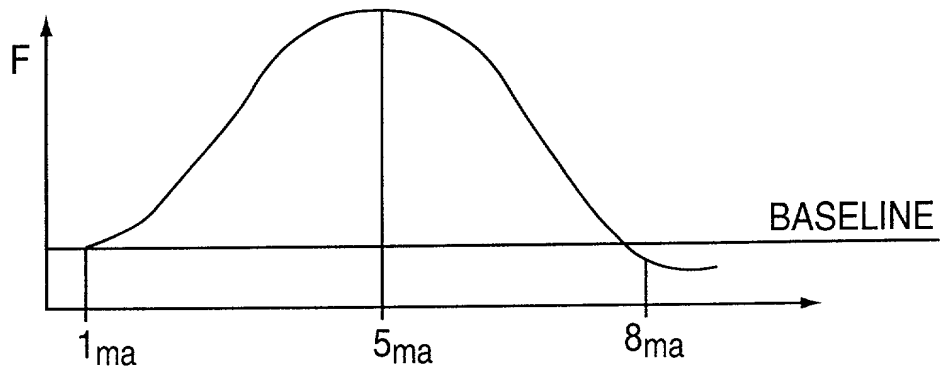

FIG. 7C

EFFECT ON PULSE RATE

RIGHT ATRIUM MUSCLE



FIG. 8A



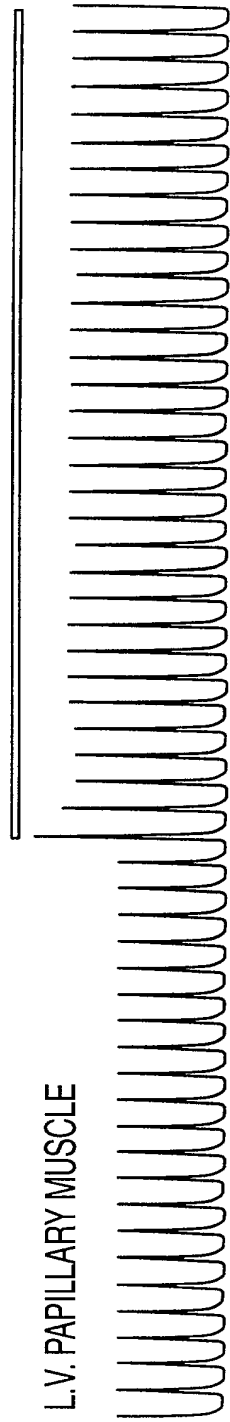

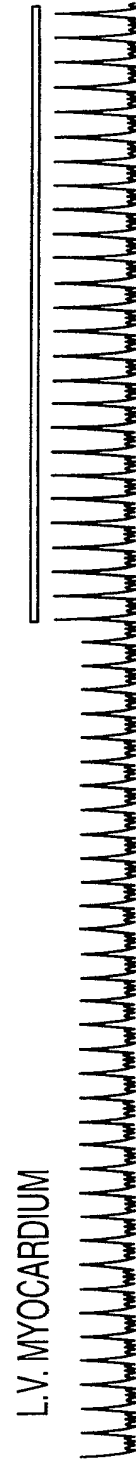

FIG. 8B

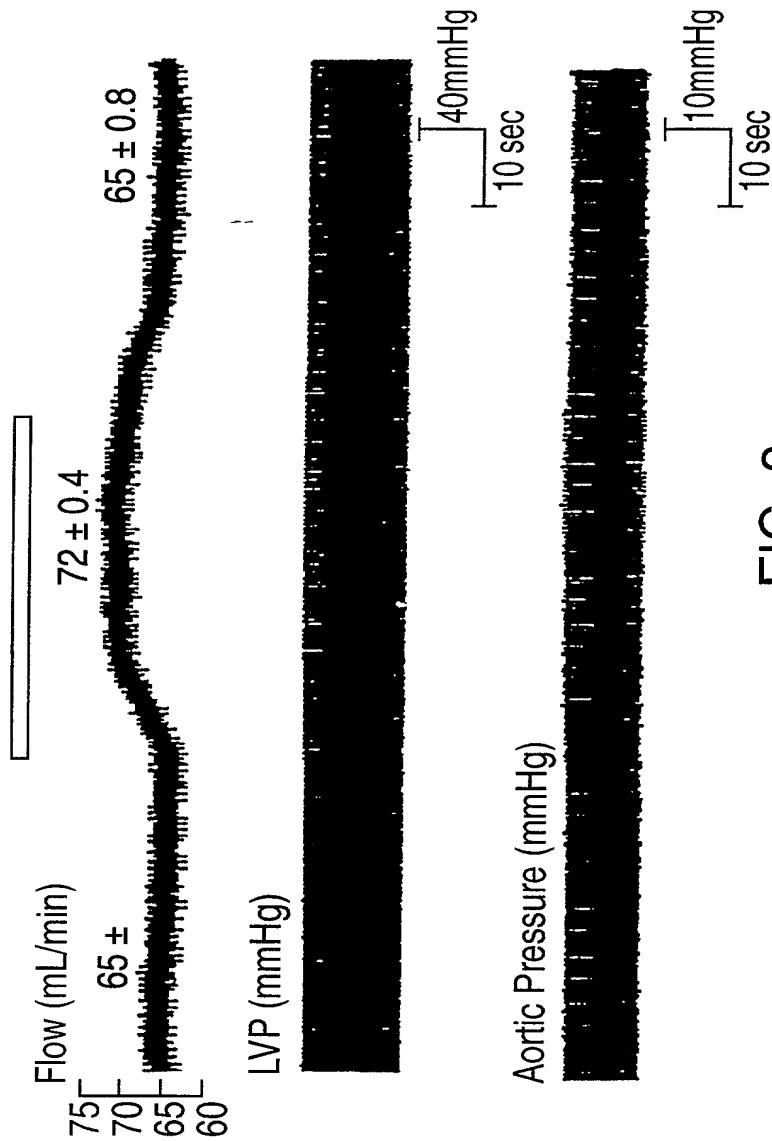

FIG. 9

FIG. 10

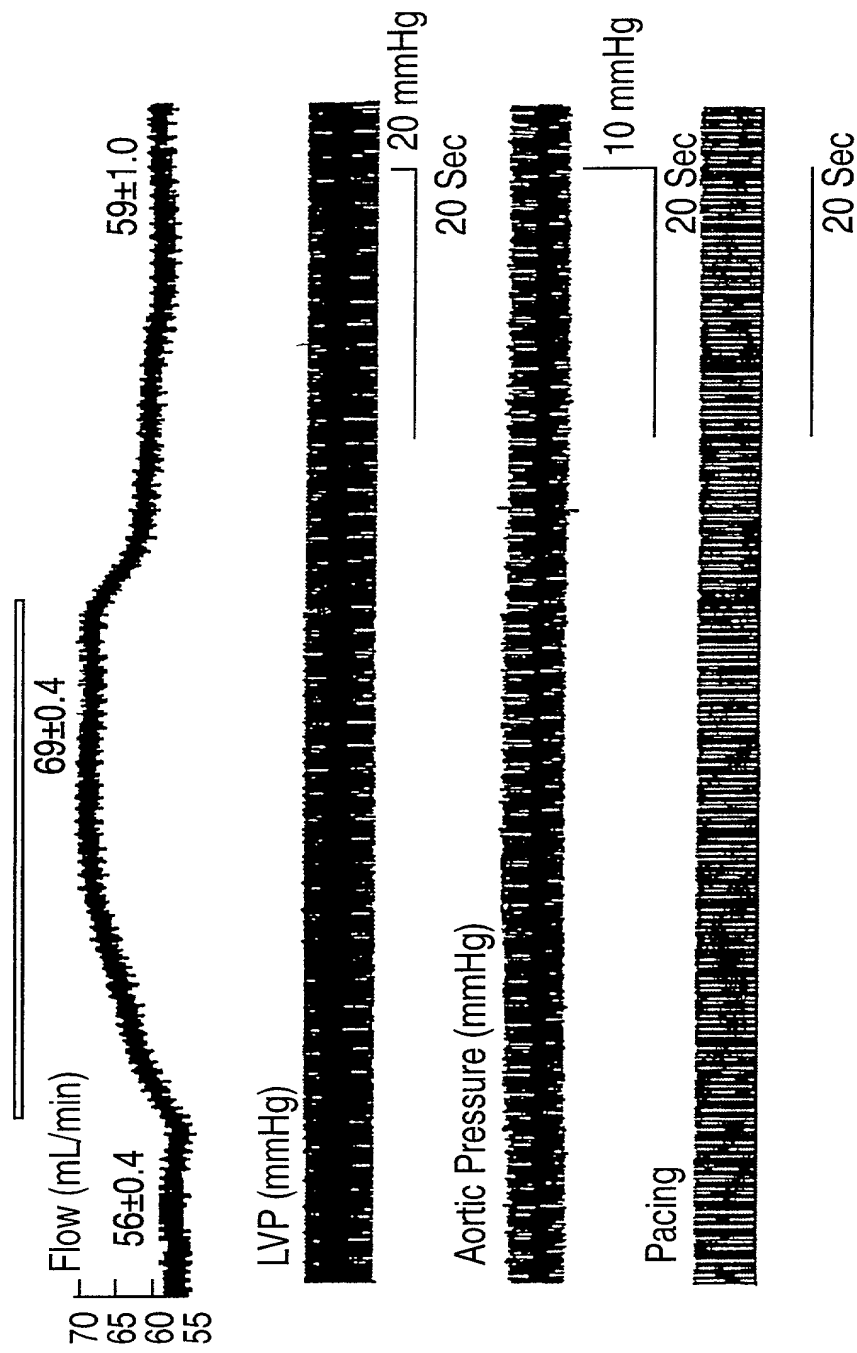

FIG. 11

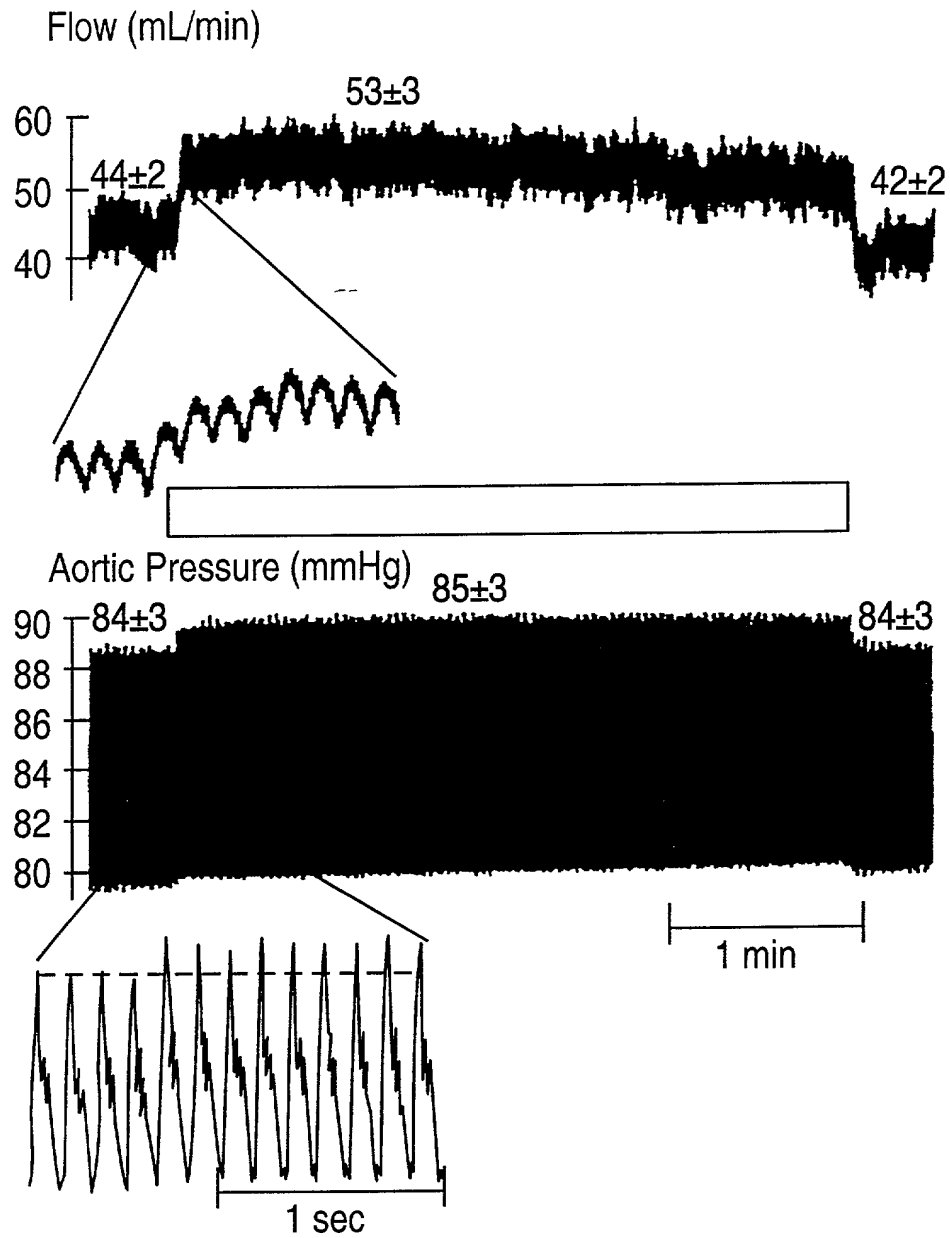

FIG. 12

14/25

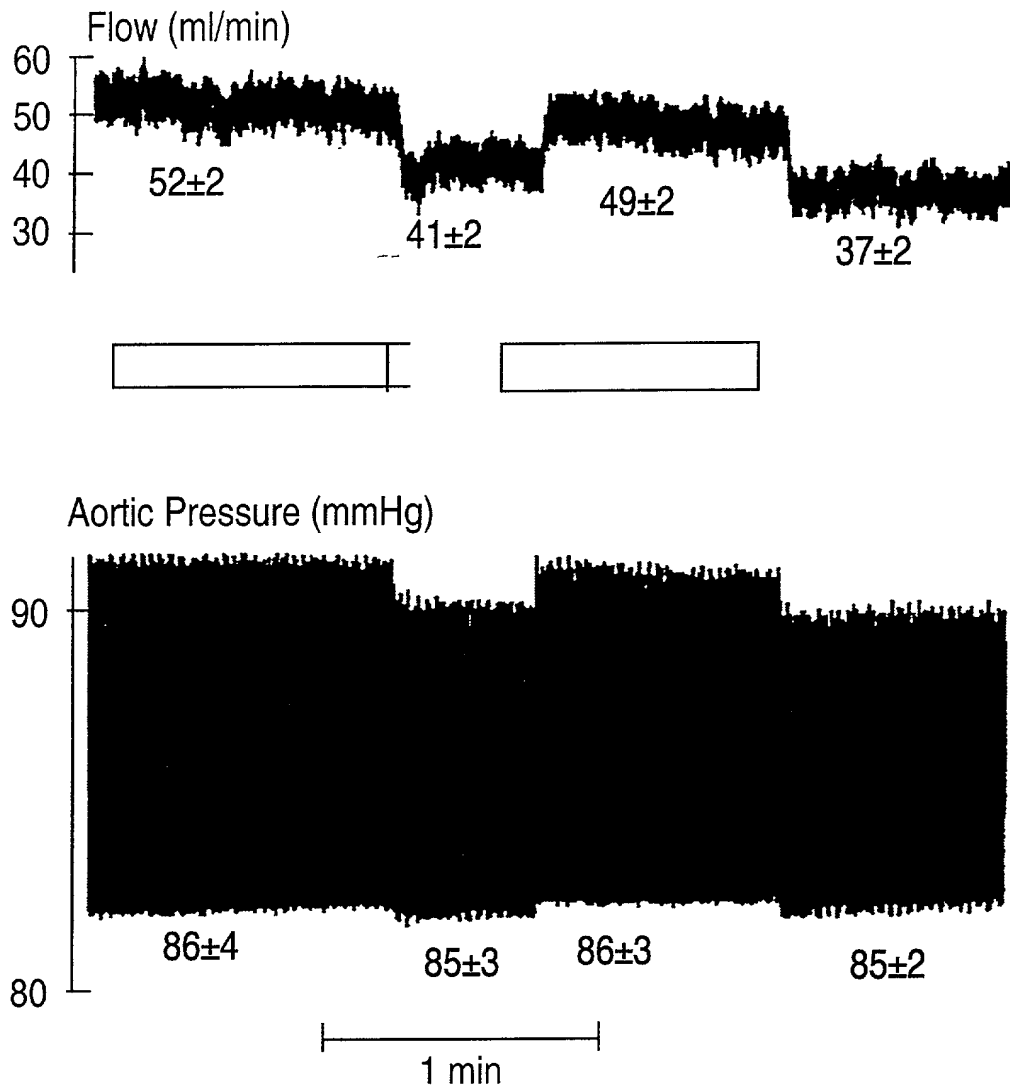

FIG. 13

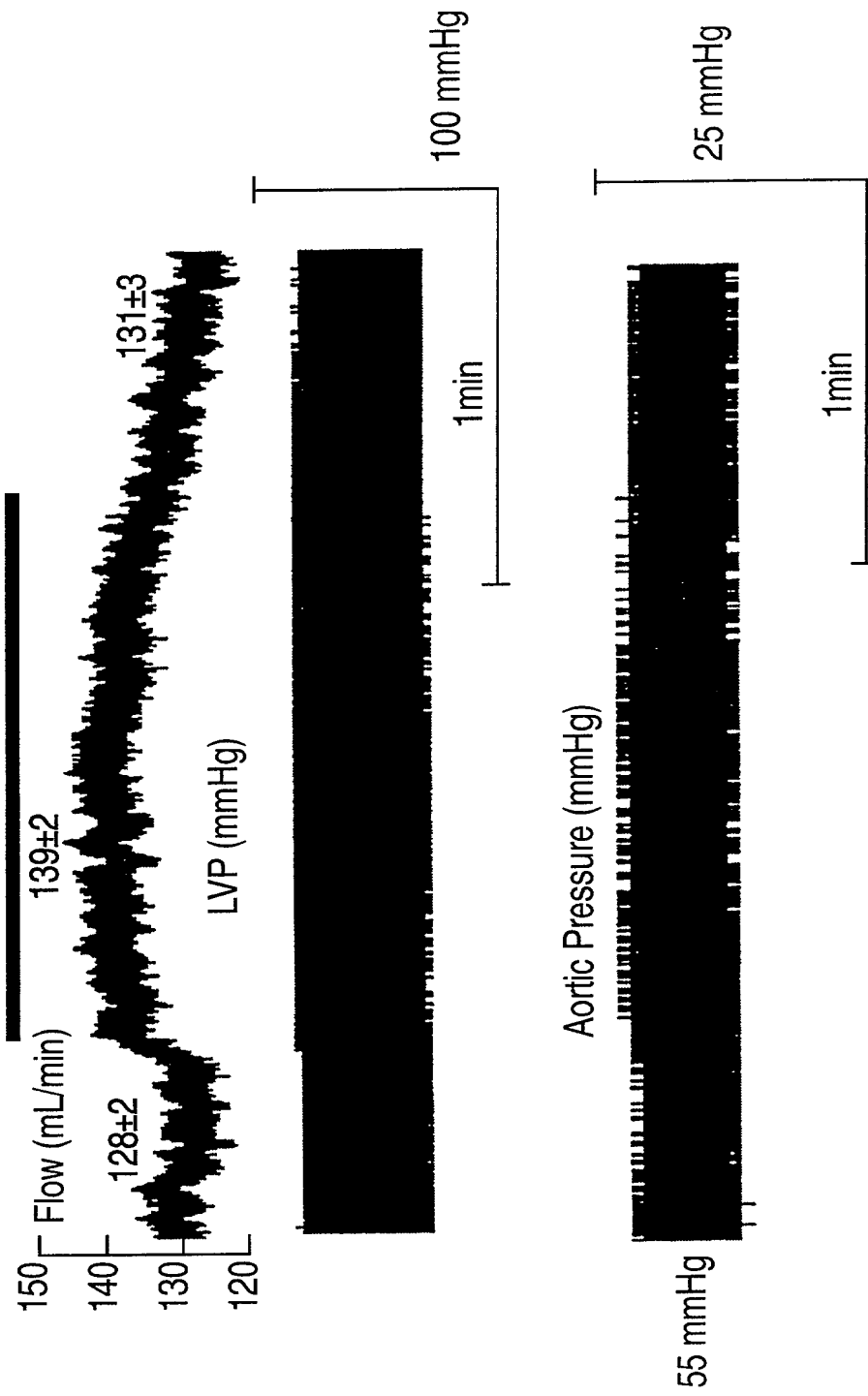

FIG. 14

FIG. 15



FIG. 16

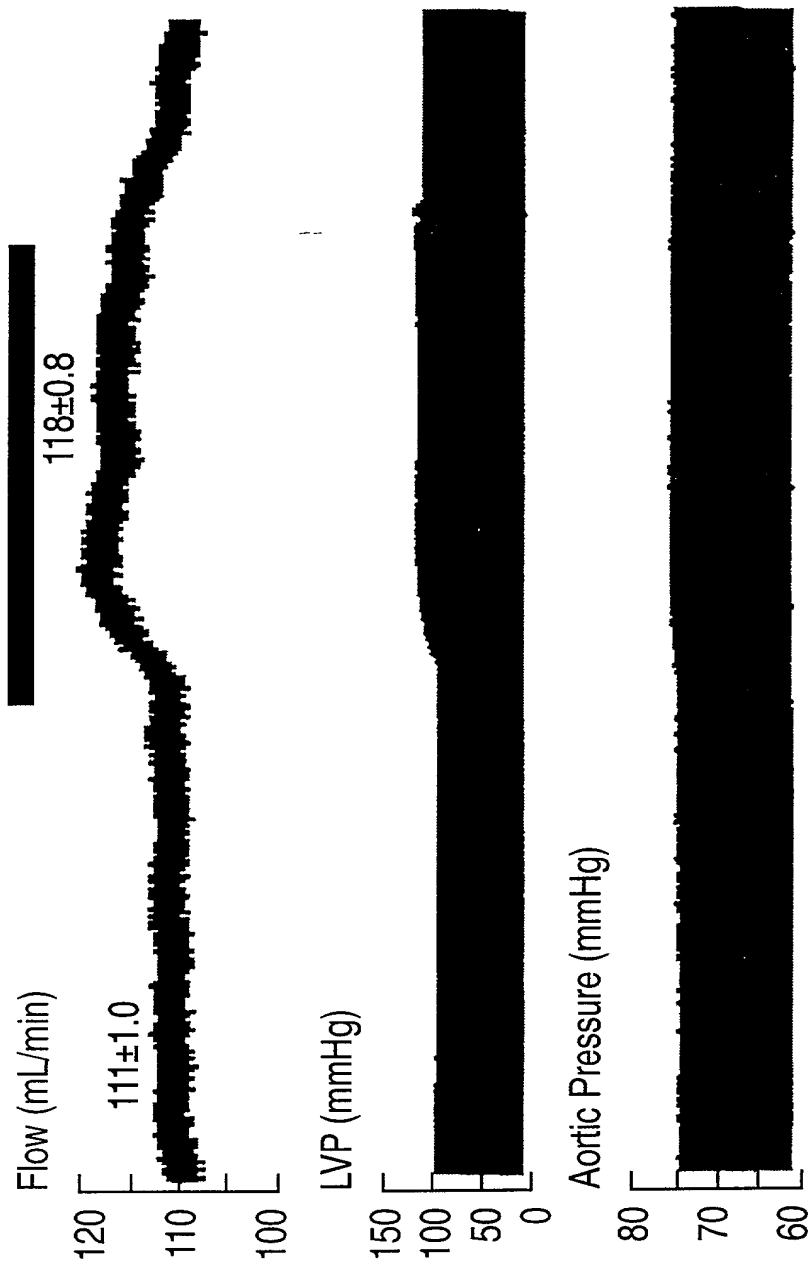

FIG. 17

FIG. 18A

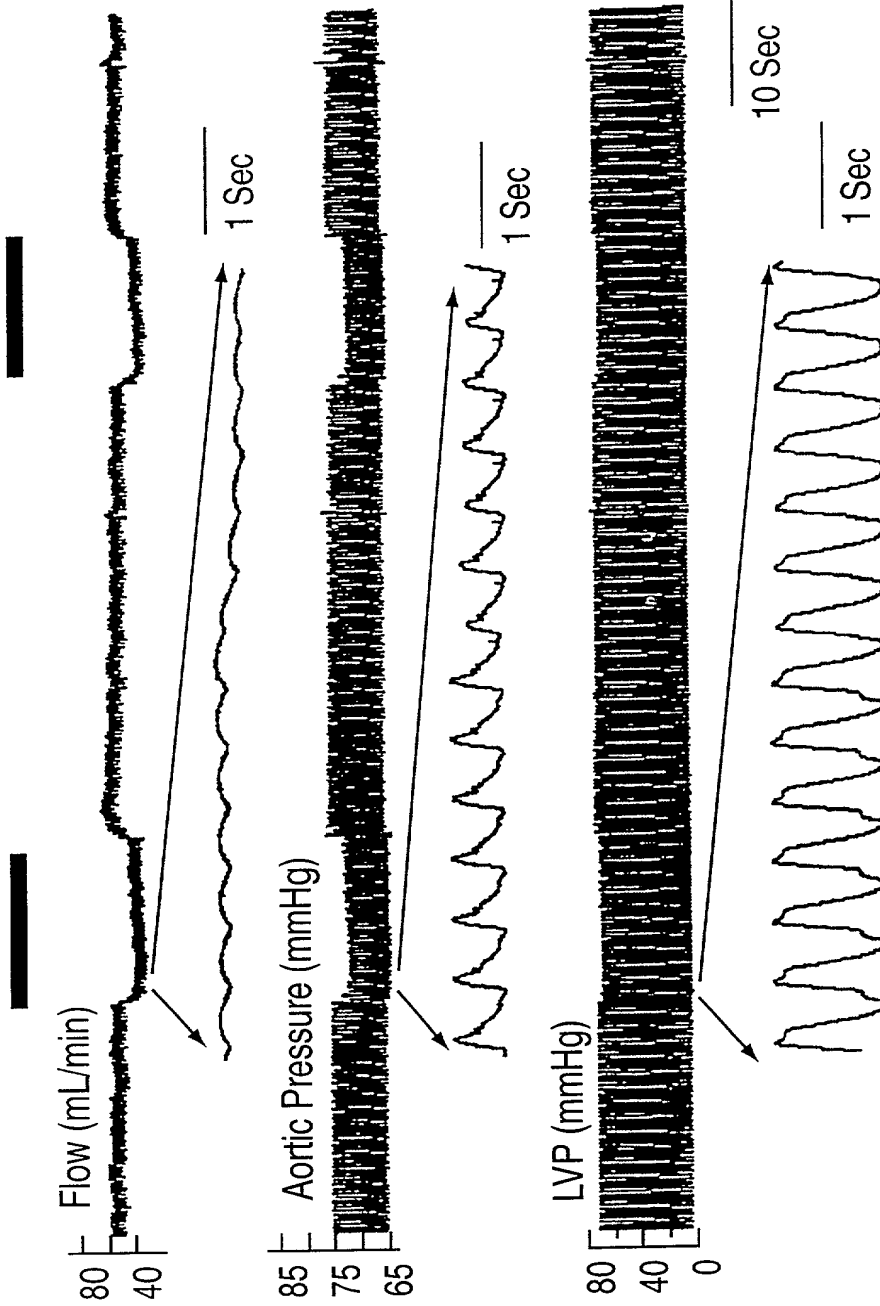

FIG. 18B

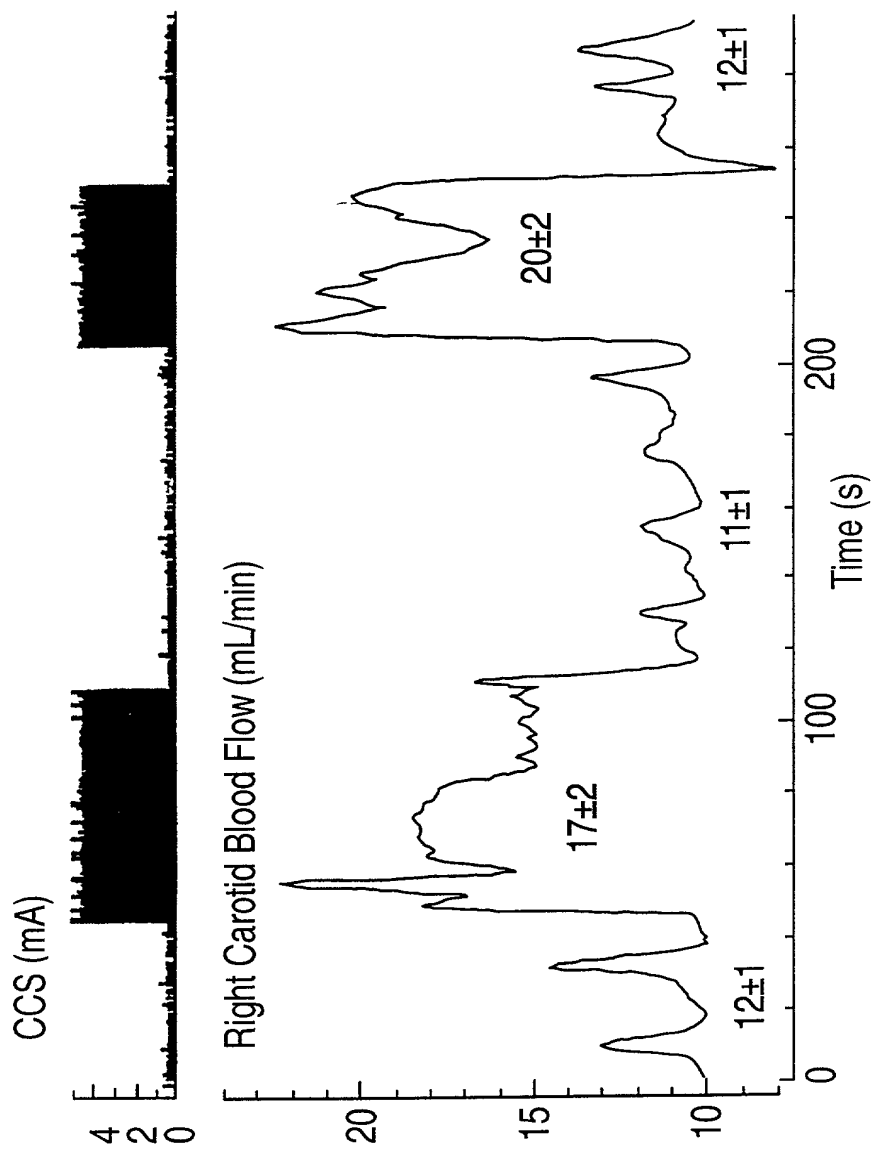

FIG. 19

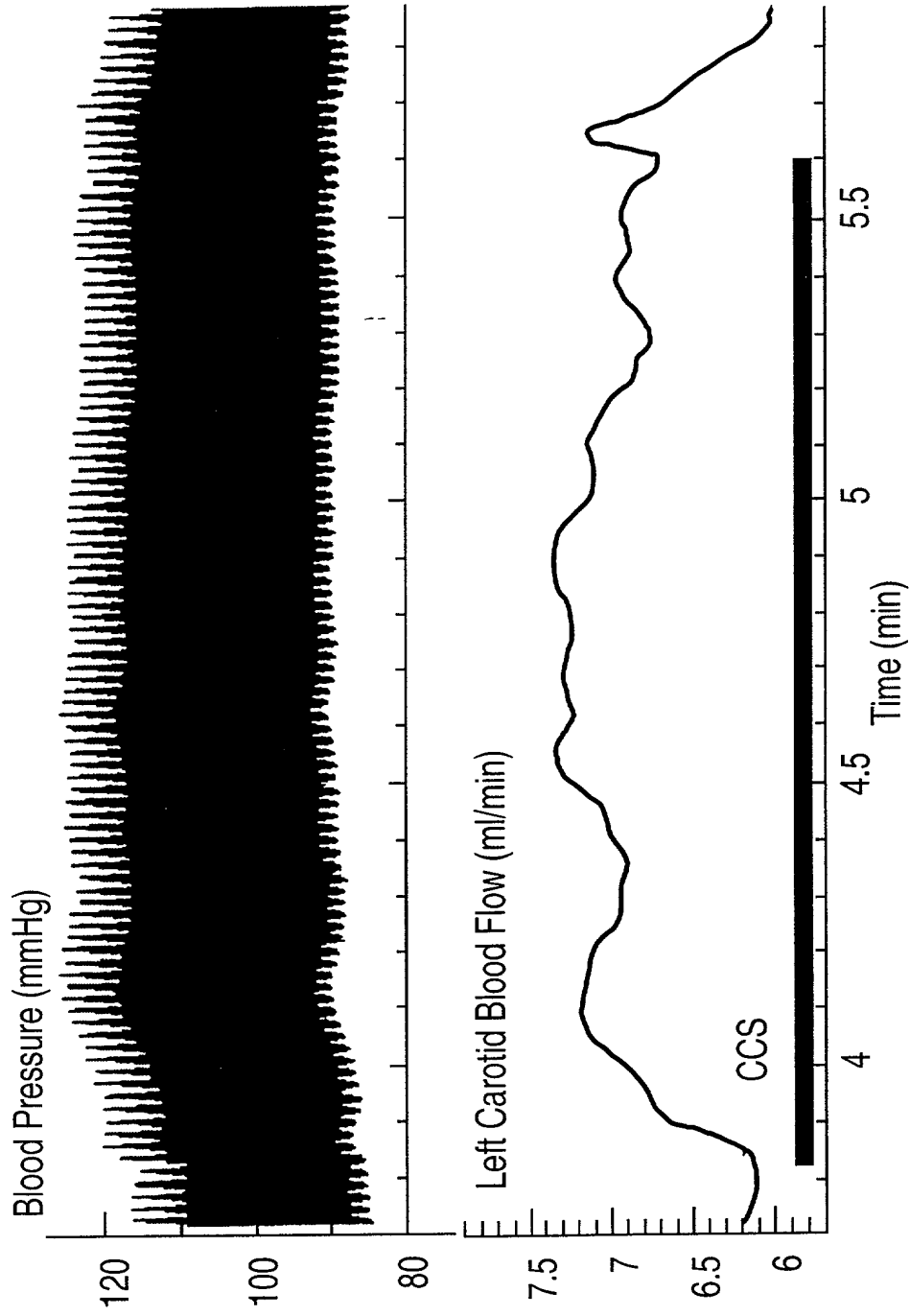

FIG. 20

Right Femoral Artery Blood Pressure (mmHg)



Left Carotid Blood Flow (ml/min)



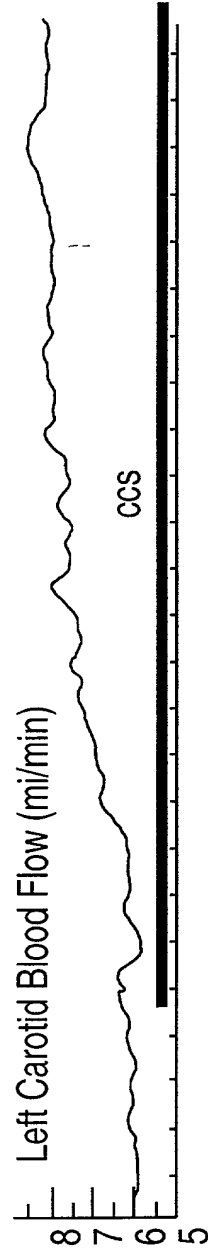

Local ECG

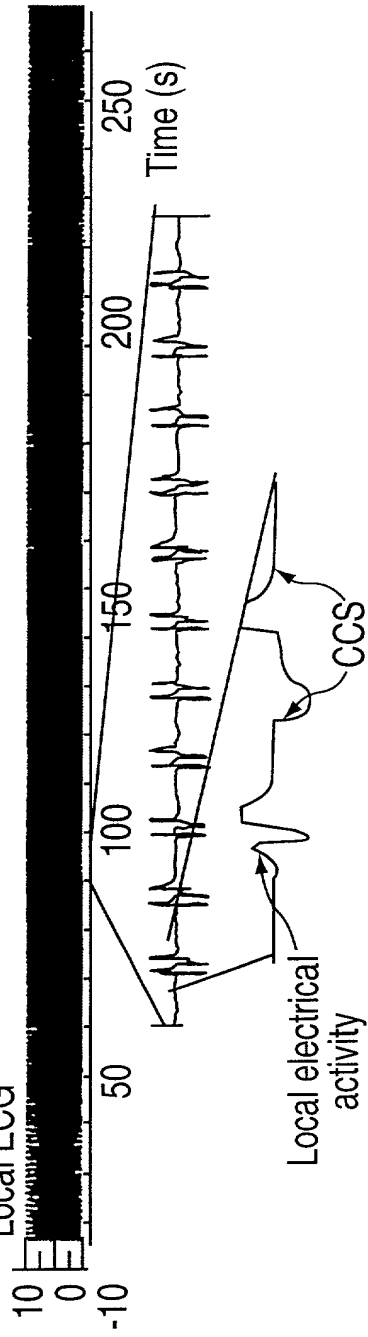

FIG. 21

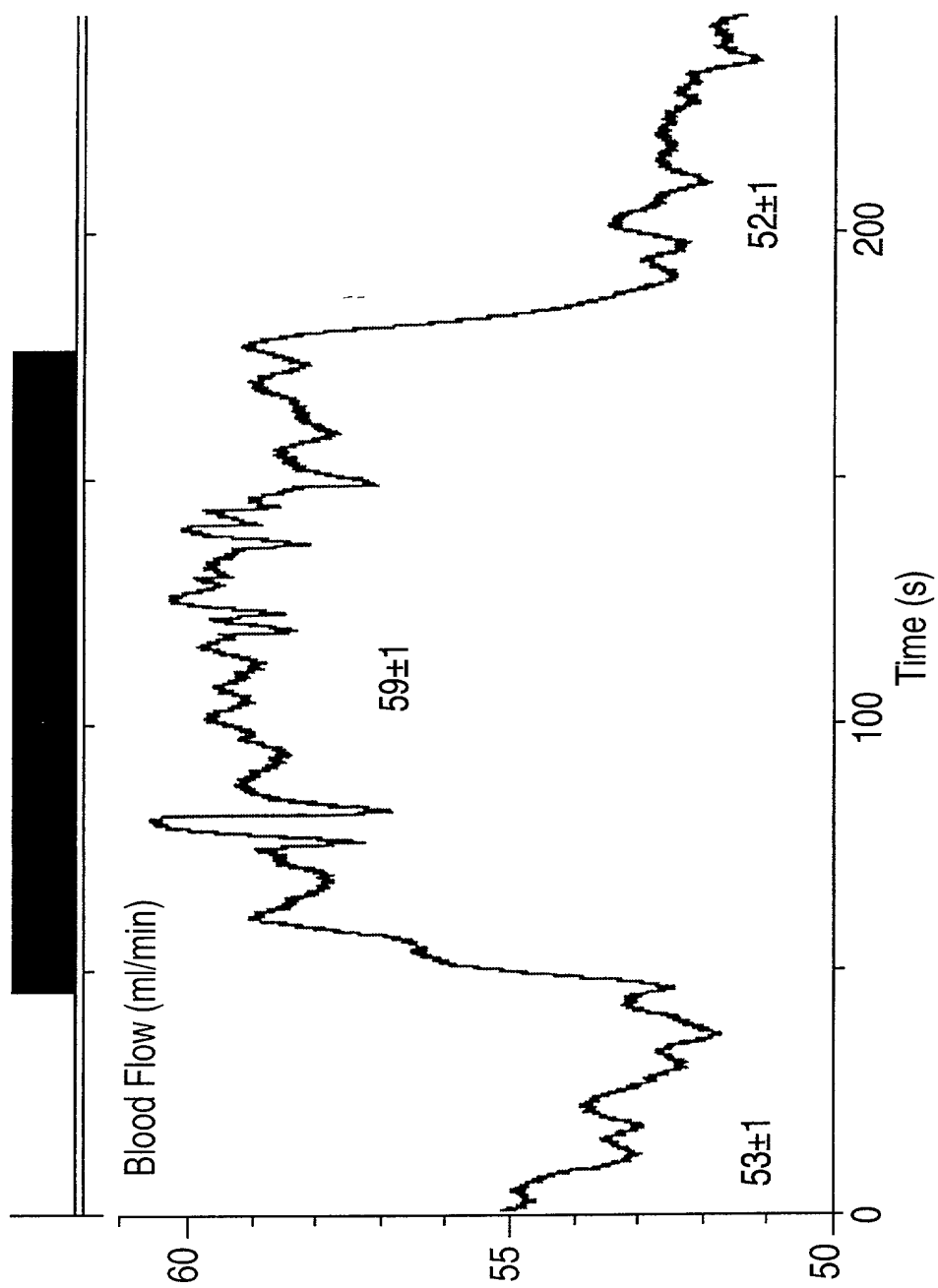

FIG. 22



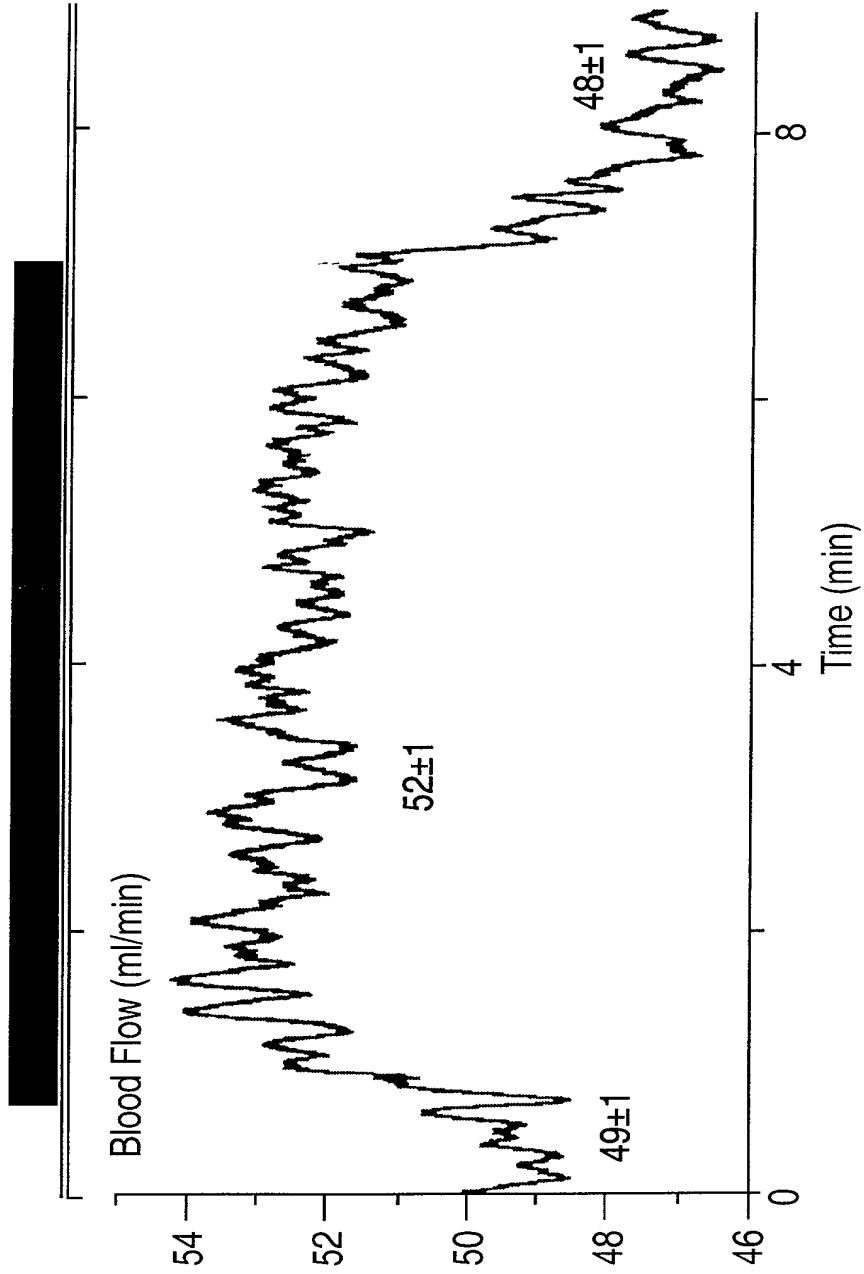

FIG. 23